









Early Dermatofibroma with Sclerosing Hemangioma features

Pearls

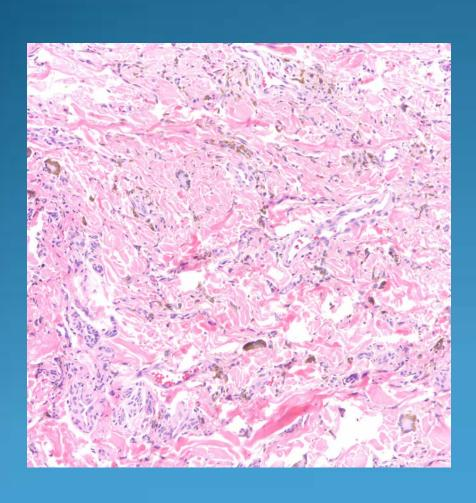

- Variably cellular spindled cell tumor
- Usually lacks epidermal hyperplasia and collagen entrapment of mature dermatofibromas
- Increased hemosiderin laden macrophages
- Scattered Touton type giant cells with hemosiderin